

Berkeley Dog & Cat Hospital

Dentistry Before and After

Patient



Before Oral ATP



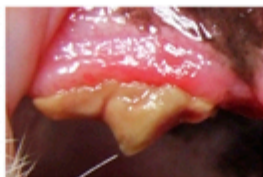

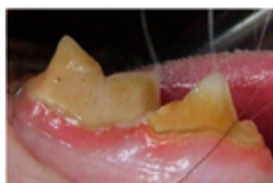

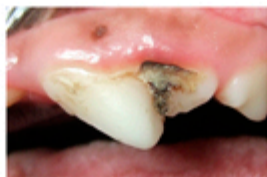

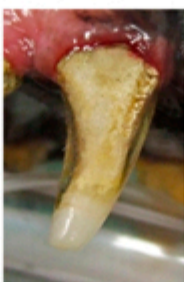

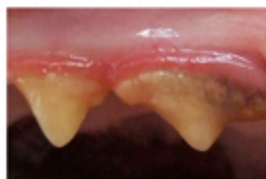

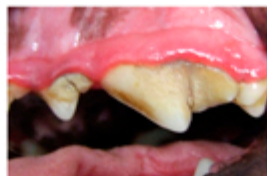

After Oral ATP

